





CASUISTIC PAPER

Berrin Erok ¹(ABDFG), Kenan Kibici ²(CDG)

An aggressive locoregional orbital rhabdomyosarcoma and Li Fraumeni syndrome

¹ Department of Radiology, University of Health Sciences, Prof Dr Cemil Tascioglu City Hospital, Istanbul, Turkey

² Department of Neurosurgery, Altinbas University School of Medicine Bahcelievler Medical Park Hospital, Istanbul, Turkey

ABSTRACT

Introduction. Rhabdomyosarcoma (RMS) is the most common pediatric soft tissue sarcoma with 10 % of the cases occurring in the orbit. Patients often present with a rapidly developing proptosis and globe displacement.

Aim. We aimed to present a very rare presentation of orbital RMS, with a giant exophytic orbital mass, a very rare presentation occurring in more advanced cases.

Description of the case. A 3-year old girl presented to our hospital with a rapidly enlarging tissue like ulcerative mass. Her past medical history was remarkable with the diagnosis of embryonal rhabdomyosarcoma (RMS) and treatment with chemoradiotherapy at the age of 15 months. On magnetic resonance imaging (MRI), there was a giant heterogeneously enhancing mass filling the right orbit and extending to the intracranial region. Li Fraumeni syndrome (LFS) was considered due to her sister death from neuroblastoma at an early age. Cytogenetic analysis revealed mutations of p53 gene, which supported our consideration.

Conclusion. RMS is a highly malignant tumor which usually occurs sporadically. However, some rare syndromes are associated with increased incidence of RMS, such as LFS.

Keywords. del17p13.1, giant orbital mass, Li Fraumeni syndrome, rhabdomyosarcoma

The list of abbreviations:

LFS - Li Fraumeni syndrome, MRI - magnetic resonance imaging, RMS - rhabdomyosarcoma

Introduction

Rhabdomyosarcoma (RMS) is the most common pediatric soft tissue sarcoma with 10 % of the cases occurring in the orbit.^{1,2} Most of the patients present in the first decade of life with mean age of 6-8 years.² Orbital RMS usually originates from eyeball but, may also

be derived from other ocular adnexal structures like eye lids.³ In primary orbital RMS, patients often present with a rapidly enlarging unilateral orbital mass associated with proptosis and globe displacement. Since the most favored location is the superonasal part of the orbit, the globe is usually displaced inferiorly or inferotemporally.⁴ Presentation with a giant exophytic orbital mass is very rare and occurs in more advanced, severe cases. Radiological imaging is important especially in the detection of local and distant extent of the disease

Corresponding author: Berrin Erok, e-mail: drberrinerok@hotmail.com

Participation of co-authors: A - Author of the concept and objectives of paper; B - collection of data; C - implementation of research; D - elaborate, analysis and interpretation of data; E - statistical analysis; F - preparation of a manuscript; G - working out the literature; H - obtaining funds

Received: 21.01.2021 | Accepted: 5.02.2021

Publication date: March 2021

and in the posttreatment follow up to detect recurrence and the late side effects of radiotherapy such as secondary malignancies.

Aim

We aimed to present a very rare presentation of orbital RMS with an exophytic giant orbital mass emerging from the right orbit in a 3 year old girl, which had been diagnosed as RMS previously.

Description of the case

A 3 year old girl of African origin presented with a unilateral eye protrusion in her right eye when she was 15



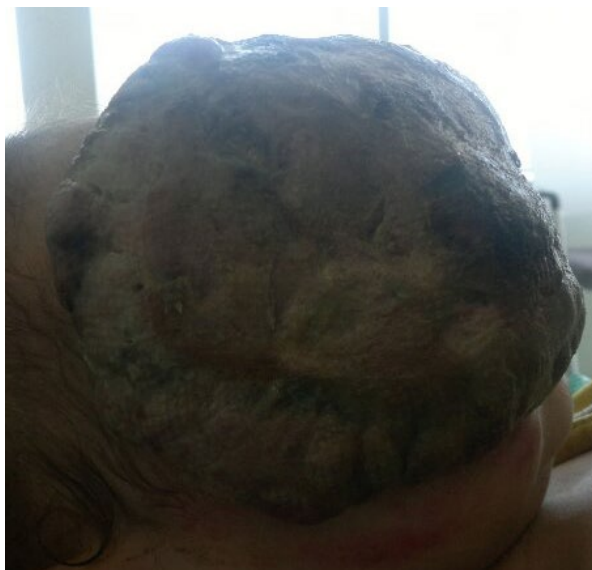

Fig. 1. Tissue like ulcerative giant mass that exits the right orbit

month old. The embryonal type RMS was diagnosed and she started on chemoradiotherapy cycles. Since she did not continue to the follow ups, there was no imaging studies to show previous state of remission. About 2 years later, she presented to our hospital with a rapidly enlarging tissue like ulcerative mass that exits the right orbit and covers most of her face (figure 1).

On magnetic resonance imaging (MRI), there was a 12x11x10 cm mass filling the right orbit and leading to invasion in its walls. The mass was heterogeneously hyperintense on T2w images (figure 2) and isointense on T1w images (figure 3) as compared to the extraocular muscles.

Following intravenous (IV) contrast administration marked heterogenous enhancement was demonstrated (figure 3).

The maxillary sinuse and ethmoidal cells were also invaded with disruption of the lamina papyracea. The mass was extending from the superior orbital fissure to the intracranial area by invading the optic nerve. The right internal carotid artery was surrounded by the mass but the flow void was normal which shows vascular patency (figure 2). There were no evidence of lymph node involvement or distant metastasis on PET-CT scan. Right orbital exentration with reconstruction by flap closure was performed and followed by radiotherapy consisting of a dose of 42 Gy in 21 pulses. Peripheral blood sample analysis with FISH technique revealed mutations of p53 gene in the form of del17p13.1 in 7% of the analyzed 200 cells (figure 4).

Follow up MRI of the orbit at the first 6 th month showed complete excision and no recurrence (figure 5). Informed consent was taken from the patient's parents.

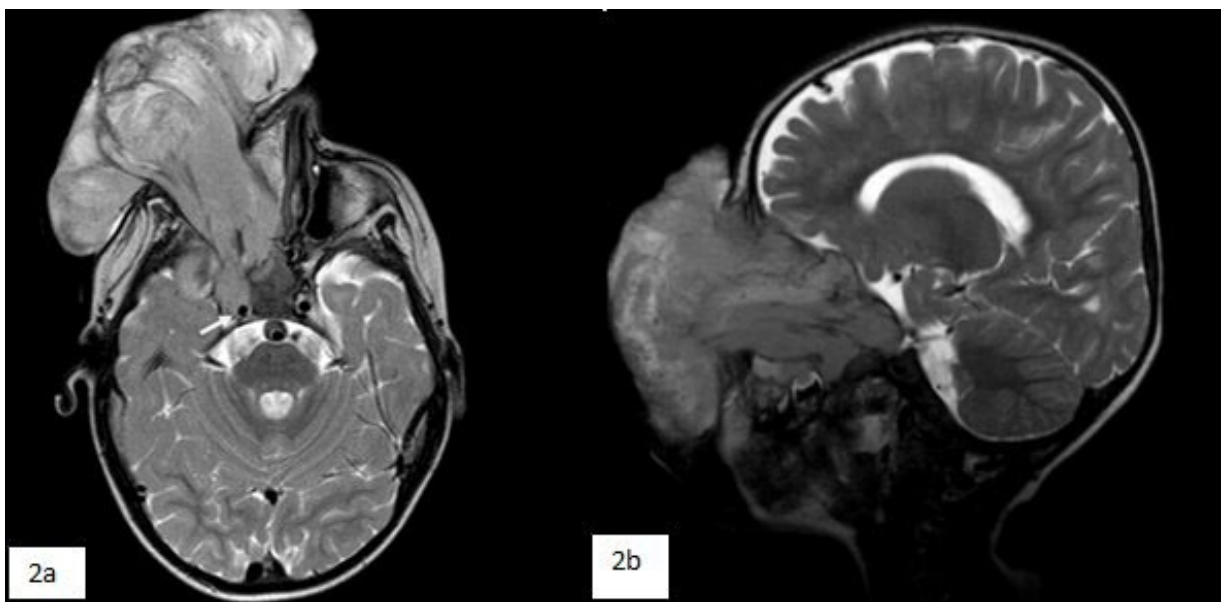

Fig. 2. Preoperative MR axial T2w image (a) and sagittal T2w image (b), showing the exophytic right orbital mass with intracranial extension, which is hyperintense as compared to the extraocular muscles. The right ICA is surrounded by the mass (a) (white arrow)

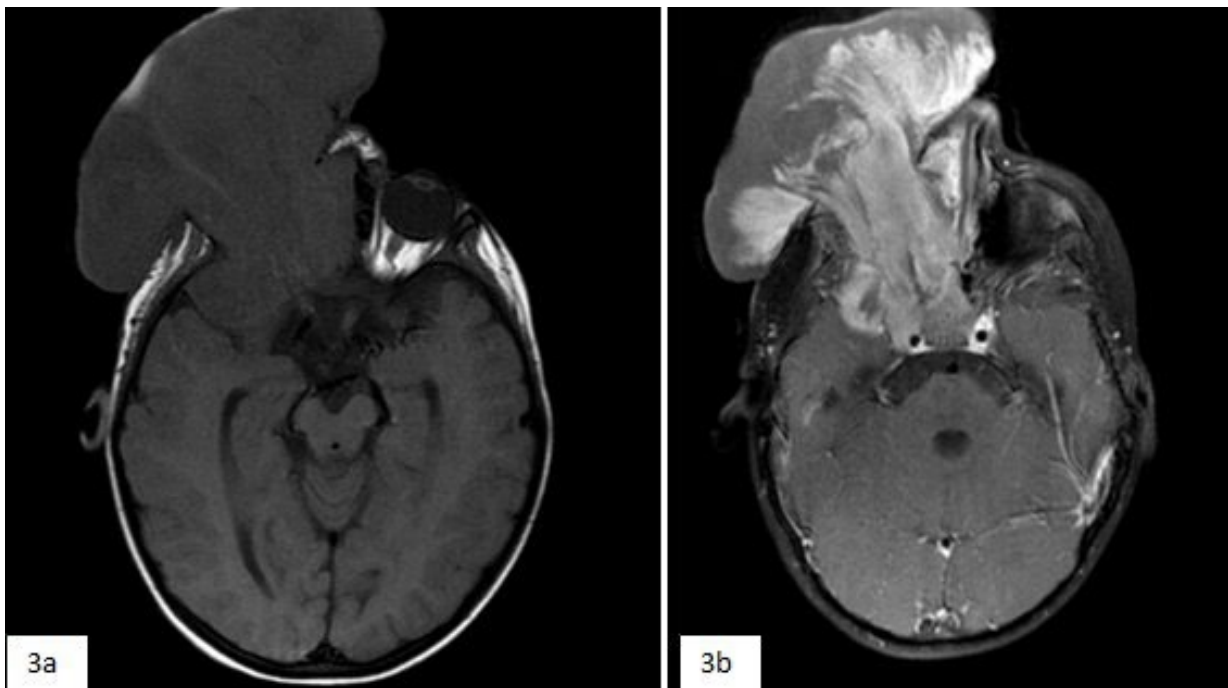

Fig. 3. Preoperative MR axial T1w image (a) showing the exophytic right orbital mass with intracranial extension, which is isointense as compared to the extraocular muscles and axial T1w postcontrast image (b) showing marked heterogenous enhancement.

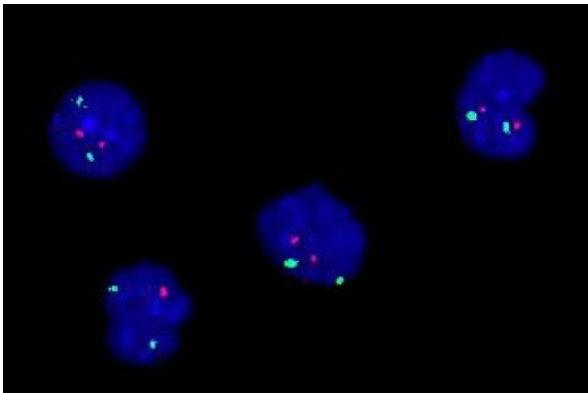

Fig. 4. Cyto-genetic analysis with FISH technique showing mutations of p53 gene in the form of del17p13.1

Discussion

Majority of the cases of orbital RMS are sporadic and there is no known specific genes responsible for direct hereditary transmission. However, RMS has been noted to occur more commonly in some familial cancer syndromes such as LFS, which is a rare inherited familial predisposition to wide range of malignant tumors with early occurrence.^{5,6} It is caused by a germline autosomal dominant mutation in the tumor suppressor gene; TP53, resulting in a malfunctioning p53 protein.⁷ The syndrome was first recognized and named in honor of two American physicians, Frederick Pei Li and Joseph F. Fraumeni, Jr. after they review the medical records of 648 childhood RMS cases.⁸ A modified diagnostic criteria was proposed by Chompret et al. for maximum clinical utility.⁹ Approximately 70 % of the patients with LFS

contain germline mutations in the p53 gene on chromosome 17p13.1.¹⁰ Our patient was diagnosed as RMS by histopathological examination when she was 1.5 year old and her sister was died due to neuroblastoma. Therefore, LFS was considered according to the Chompret criteria and supported by the cytogenetic analysis.⁹

Previously, RMS was believed to be originated from skeletal muscle cells. However, since it can occur anywhere in the body even where the skeletal muscle is not present, now it is thought that it originates from pluripotent mesenchymal cells that go on to differentiate into striated muscle.¹¹ Therefore, contrary to the early belief, orbital RMS do not arise from extraocular muscles but rather develop from primitive mesenchymal cells. RMS is one of the small round blue cell tumors and is classified histologically into 3 main subtypes: embryonal, alveolar and pleomorphic. Embryonal RMS which accounts the majority of the cases (80%) of orbital RMS, affects more frequently children than adults and generally has a favorable prognosis. The alveolar variant which is less frequent in the orbit, is the most anaplastic type and has a poor prognosis.¹²

The principle imaging modality in the assessment of the primary tumor and intracranial involvement is MRI with its multiplanar imaging capacity, excellent soft tissue resolution, the advantage of bone marrow assessment and the lack of radiation. It is highly effective in determining the epicenter of the tumor and the intracranial extent. However, CT is also useful with its superiority in cortical bone assessment and detection of calcifications. Orbital RMS is usually extraconal or both

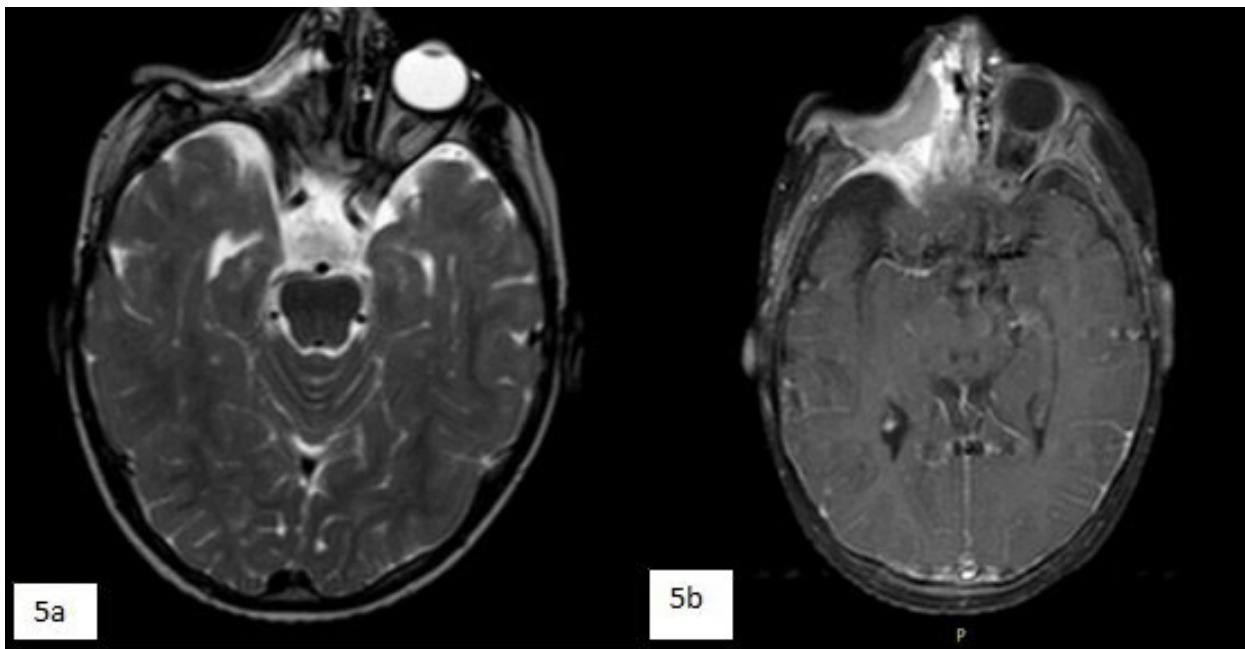

Fig. 5. Posttreatment MR at 6 th month, axial T2w image (a) and axial T1w postcontrast image (b) showing complete excision and no recurrence

intra and extraconal. The epicenter of the embryonal subtype is usually the superonasal part whereas the alveolar subtype is more common in the inferior part of the orbit.⁴ The tumor is well defined in early stages but later with the invasion of the pseudocapsule, the borders may become ill defined. On nonenhanced CT, the mass is usually seen as an irregular shaped soft tissue lesion that is isodense to the extraocular muscles. Calcification is rare in untreated tumors and occur only with bony destruction.¹³ On MRI, the mass is isointense compared to extraocular muscles and hypointense with respect to the orbital fat on T1w images. On T2w images, the mass shows typical bright T2w signal with respect to both extraocular muscles and orbital fat. Following IV contrast administration moderate to marked heterogeneous enhancement is observed, which is best seen with fat suppression. Although, the alveolar and pleomorphic subtypes demonstrates large areas of necrosis and hemorrhages, it is uncommon for an embryonal RMS.¹² However, it may be seen also in embryonal RMS as a posttherapeutic change or as a result of fast growing like in any other tumor. The mass distort the globe and extraocular muscles but rarely invades these structures. At advanced stages, because of the rapid growth and aggressive nature of the tumor, adjacent bone and soft tissue invasion is frequent, however intracranial extension is relatively uncommon.¹³ The differential diagnosis based on radiological findings include orbital metastasis of neuroblastoma (NBL), primary orbital NBL and orbital RMS. Moreover, extremely rarely, primary orbital retinoblastoma RBL has been reported to be presented as a giant orbital mass.¹⁵ For differentiation, further

systemic evaluation and histopathological examination is needed.

In orbital RMS recurrence was reported in about 17% of the cases with 92% being local and 8% being distant recurrence occurred at a median time of 18 months.¹⁶ However, in our patient since we could not be able to obtain posttreatment follow up imagings to show her remission state, we could not say this is a recurrent tumor. Therefore, it is possible that this is a residual mass rapidly grown in size. Treatment of orbital RMS is composed of combinations of surgery, radiotherapy and chemotherapy depending on the stage of the disease.

Conclusion

RMS is a highly malignant tumor which usually occurs sporadically. However, some rare syndromes are associated with increased incidence of RMS, such as LFS. Prognosis is favorable for localized orbital RMS with the help of current advances in the diagnosis & treatment especially in the embryonal subtype. Since the most important factor having positive influence on survival is more localized disease, follow up of patients with imaging after treatment is essential and MRI is the preferred imaging modality due to lack of exposure to ionizing radiation.

References

1. Li A, Blandford A, Chundury RV, et al. Orbital rhabdomyosarcoma in a child with Leigh syndrome. *J AAPOS*. 2018;22(2):150-152.
2. Singh AP, Gupta AK, Mathur V, Barolia DK. Embryonal rhabdomyosarcoma of the orbit in a child. *Med J DY Patil Vidyapeeth*. 2018;11:276-278.

3. Shields C, Shields J, Honavar S, et al. Clinical Spectrum of Primary Ophthalmic Rhabdomyosarcoma. *Ophthalmology*. 2001;108:2284-2292.
4. Chung EM, Smirniotopoulos JG, Specht CS, Schroeder JW, Cube R. From the archives of the AFIP: Pediatric orbit tumors and tumorlike lesions: nonosseous lesions of the extraocular orbit. *Radiographics*. 2007;27(6):1777-1799.
5. Robertson JC, Jorczyk CL, Oxford JT. DICER1 Syndrome: DICER1 Mutations in Rare Cancers. *Cancers (Basel)*. 2018;10(5):143.
6. Hisada M, Garber JE, Fung CY, Fraumeni JF, Li FP. Multiple primary cancers in families with Li-Fraumeni syndrome. *J Natl Cancer Inst*. 1998;90(8):606-611.
7. Varley JM. Germline TP53 mutations and Li-Fraumeni syndrome. *Hum Mutat*. 2003;21(3):313-320.
8. Li FP, Fraumeni JF Jr. Soft-tissue sarcomas, breast cancer, and other neoplasms. A familial syndrome? *Ann Intern Med*. 1969;71(4):747-752.
9. Chompret A, Abel A, Stoppa-Lyonnet D, et al. Sensitivity and predictive value of criteria for p53 germline mutation screening. *J Med Genet*. 2001;38:43-47.
10. Bachinski LL, Olufemi S, Zhou X, et al. Genetic mapping of a third Li-Fraumeni syndrome predisposition locus to human chromosome 1q23. *Cancer Res*. 2005;65(2):427-431.
11. Karcioğlu ZA, Hadjistilianou D, Rozans M, DeFrancesco S. Orbital rhabdomyosarcoma. *Cancer Control*. 2004;11(5):328-333.
12. Weiss S, Goldblum J. *Rhabdomyosarcoma*. Weiss S, Goldblum J, ed. *St Louis, CV Mosby Co: Saunders*; 2013:785-835.
13. Heran F, Berges O, Blustajn J, et al. Tumor pathology of the orbit. *Diagn Interv Imaging*. 2014;95:933-944.
14. Huh WW, Mahajan A. *Ophthalmic oncology*. Esmaeli B, ed. *Boston, Mass, USA: Springer*; 2011:61-67.
15. Kılıcı K, Erok B, Akın O. A Rare Presentation of Retinoblastoma as a Fungating Orbital Mass: A Case Report. *J Acad Res Med*. 2020;10(3):298-302.
16. Sohaib S.A. Moseley I. Wright J.E. Orbital rhabdomyosarcoma-the radiological characteristics. *Clin Radiol*. 1998;53:357-362.